

Case Report

Sino Ocular Zygomycosis Caused by *Syncephalastrum racemosum* in a Diabetic Patient

Dr. Jayaprakash Rao S¹, Dr. Sasikala G¹, Dr. Haseeba Tanveer², Dr. Alekhya P², Dr. Jayalakshmi L³

¹Prof. of Microbiology Osmania medical college, Hyderabad, Telangana, India

²3rd yr Postgraduate of Microbiology Osmania medical college, Hyderabad, Telangana, India

³Associate Prof. of Microbiology Osmania medical college, Hyderabad, Telangana, India

*Corresponding author

Dr Srinivasan Sampath

Email: jayalingam12@yahoo.com

Abstract: Invasive sinoocular Zygomycosis is a fulminant opportunistic disease often affecting poorly controlled diabetics of all ages commonly caused by genera *Rhizopus*, *Mucor* and *Rhizomucor*. *Syncephalastrum racemosum* belongs to Zygomycetes group of fungi known to cause skin & soft tissue infections but invasive infections were rarely reported. We report a sino ocular infection caused by *Syncephalastrum racemosum* in a 58 year diabetic woman clinically diagnosed as left sided rhinosinusitis with involvement of orbit. Treatment with surgical debridement, antifungal therapy with Amphotericin B along with correction of underlying metabolic acidosis and glycemic control saved the patient.

Keywords: Zygomycosis, *Syncephalastrum*, opportunistic, rhinosinusitis, metabolic acidosis

INTRODUCTION

Zygomycosis is an acute or chronic infection caused by several fungal agents belonging to phylum Zygomycota. These are the saprophytic fungi found ubiquitously in the environment and highly opportunistic pathogenic organisms invariably entailing in fatal consequences, especially when an obvious predisposing condition like diabetes mellitus, immunocompromised condition is present. Phylum Zygomycota includes order Mucorales and order Entomophthales. *Syncephalastrum* belongs to order Mucorales. Mycosis caused by fungi belonging to order Mucorales is also called as Mucormycosis [1,2] and seen in different anatomical sites - paranasal, rhino-orbital, rhino-orbito-cerebral, pulmonary, gastro intestinal, disseminated [3].

CASE REPORT

A 58 year old woman, diabetic for more than 10 years presented with foul smelling nasal discharge since 8 days, decreased vision & proptosis of left eye since 1 day. She was clinically diagnosed as rhinosinusitis with probable involvement of left orbit. Biopsy material collected after Diagnostic Nasal Endoscopy (DNE) from sphenoidal recess, maxillary antrum and ethmoidal crest were received at Microbiology Laboratory along with nasal discharge for

bacterial and fungal culture. The biopsy specimen was also sent for histopathological examination.

On microscopy using 10% KOH wet mount preparation, the biopsy specimen revealed broad, aseptate, irregular, nonbranching hyphae in necrotic material (Fig 1). The same microscopy report was informed immediately to the clinician. Both the biopsy and nasal secretion specimens were inoculated on Blood agar, MacConkey agar and Brain Heart Infusion broth for bacterial culture and incubated at 37°C. For fungal culture the specimens were inoculated on Sabouraud's Dextrose Agar (SDA) with chloramphenicol and also on SDA with chloramphenicol & actidione. These fungal cultures were incubated at 25°C. White cottony growth was observed on blood agar and SDA with chloramphenicol after 48 hrs and the growth turned grey black and profuse after 4 days of incubation (fig 2). Lacto phenol cotton blue preparation of the isolates was observed under 40X magnification of microscope. Broad, non septate, irregular, non branching hyphae with spores arranged in cylindrical merosporangia on the swollen tips of short sporangiophores arising from hyphae were observed. No rhizoids were seen (fig 3). No growth was observed on SDA with chloramphenicol and actidione. Hematoxylin and eosin staining of histopathology

section was reported as showing broad nonseptate hyphae. Complete blood picture revealed neutrophilia and leucocytosis. High blood sugar levels and HBA₁C level of 9.1 report revealed uncontrolled diabetes mellitus. Urine examination revealed presence of glucose and ketones suggesting ketoacidosis.



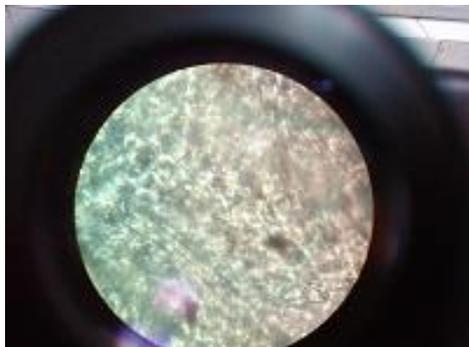

Fig-1: 10% KOH mount of biopsy specimen showing broad aseptate ribbon like hyphae in necrotic material, 40 x magnifications



Fig-2: White cottony growth turning to grey black on SDA with Chloramphenicol after 48 hours of incubation at 25°C



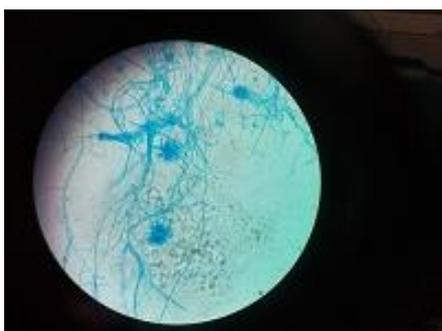

Fig-3: Lactophenol Cotton blue mount of culture isolate showing broad, nonseptate hyphae and spores arranged in cylindrical mesosporangia on swollen tips of sporangiophores, 40x magnification

Rapid mycelial growth on SDA with chloramphenicol & blood agar and absence of growth on SDA with actidione suggest that the isolate was Zygomycetes. The broad nonseptate, ribbon like, irregular hyphae with spores within cylindrical mesosporangia arranged on the swollen tips of

sporangiophores suggest morphological identification as *Syncephalastrum racemosum*. Treatment with parenteral amphotericin B was started immediately after microscopy report. Surgical debridement, aggressive therapy with parenteral amphotericin B and correction of underlying metabolic acidosis with proper glycemic control resulted in good prognosis.

DISCUSSION

Among the different morphological forms of Zygomycosis rhino-orbital form was the most common and may progress further to rhino-orbito-cerebral form. These fungi are usually harmless commensals but in extraordinary circumstances they can cause invasive disease. The infection may start with inhalation and deposition of spores on nasal turbinates [4]. Sporulation and growth requires the host defences to be compromised or some debilitating illness as identified in over 95% of cases. The commonest predisposing factor for invasive Zygomycosis is uncontrolled diabetes mellitus with an overall prevalence of 0.15% of diabetics [5].

Diabetic patients are predisposed to mucormycosis because of the decreased ability of their neutrophils to phagocytose and to adhere to the endothelial walls. Further the acidosis and hyperglycemia provide an excellent environment for the fungus to grow [6,7]. The prognosis in mucormycosis has markedly improved over the past 30 years with 90% survival rate [8, 9]. Chakraborty *et al.* analysed 178 hospitalised cases of zygomycosis in northern India and found co-existing uncontrolled diabetes in 73.6% of patients [10].

Syncephalastrum racemosum causing intra-abdominal zygomycosis was described by Schelbusch *et al.*, which was successfully treated with partial surgical debridement and Amphotericin B lipid complex [11]. Baradkar VP *et al.* reported the first case of Sino-orbital infection by *Syncephalastrum racemosum* in a chronic hepato-renal disease patient [4]. Later rhino-orbital-cerebral disease in a diabetic on oral hypoglycemic agents was reported by Alice JM *et al.* [12]. Fulminant pneumonia caused by *Syncephalastrum racemosum* in an immune compromised Non – Hodgkin lymphoma patient was described by Georgina RG *et al.* [13].

At present Amphotericin B is the drug of choice for Zygomycosis as it is effective in eradicating the primary lesion and also can control micro metastasis. Incorporation of these drugs in liposomes results in reduced nephrotoxicity due to altered physiological distribution [11, 14]. Surgery remains the primary mode of treatment. Early institution of medical and surgical therapy is an important factor in favouring good outcome.

CONCLUSION

High index of clinical suspicion of invasive fungal infection in immunosuppressed patients is required. Proper communication between clinician and Microbiologist help in early institution of therapy that helps in good prognosis.

REFERENCES

1. Chander J; Zygomycosis, Chapter 25. In Textbook of Medical Mycology. 3rd Edition, Mehta Publishers, 2013; 361-375.
2. Washington Winn Jr., Stephen A, William J, Elmer K, Gary P, Schreckenberger P, Woods G; Mycology, Chapter 21. In Koneman's Color Atlas and textbook of diagnostic Microbiology. 6th edition, Lippincott Williams & Wilkins publishers, 2009; 1170-1174, 1238.
3. Mangaraj S, Sethy G, Patro MK, Padhi S; A rare case of subcutaneous mucormycosis due to *Syncephalastrum racemosum*: Case report and review of literature. Indian J Med Microbiol, 2014; 32(4): 448-51
4. Baradkar VP, Mathur M, Panda M, Kumar S; Sino-orbital infection by *Syncephalastrum racemosum* in chronic hepatorenal disease. Journal of oral and maxillofacial pathology, 2008; 12(1): 45-47.
5. Hayat M, Mushtaq S, Saba S, Saif R; Rhino-orbital-mucormycosis as a presenting manifestation of gestational diabetes mellitus. Indian J EndocrinolMetab, 2011; 15(suppl 1): 65-66.
6. Sugar AM. Mucormycosis. Clin Infect Dis, 1992; 14(1): 126-9.
7. Mathebula SD. Rhino-orbital mucormycosis – case report. The South African optometrist, 2006; 65(2): 78-81.
8. Ravindra V. Shinde, Geeta S. Karande, S.T. Mohite, S.R. Patil. Rhino-Orbital Mucormycosis in Diabetes Mellitus. J ClinDiagn Res, 2013; 7(6): 1145-1147.
9. Roden MM, Zaoutis TE, Buchanan WL, Knudsen TA, Sarkisova TA, Schaufele RL, *et al.*; Epidemiology and outcome of Zygomycosis: a review of 929 reported cases. Clin Infect Dis, 2005; 41(5):634-53.
10. Chakrabarti A, Das A, Mandal J, Shivprakash MR, George VK, Tarai B, *et al.*; The rising trend of invasive Zygomycosis in patients with uncontrolled diabetes mellitus. Med Mycol, 2006; 44(4):335-42.
11. Schlebusch S, Looke DF. Intraabdominalzygomycosis caused by *Syncephalastrum racemosum* infection successfully treated with partial surgical debridement and high dose Amphoptericin B Lipid complex. J ClinMicrobiol, 2005; 43(11):5825-5827.
12. Mathuram AJ, Mohanraj P, Mathews MS; Rhino-orbital-cerebral infection by *Syncephalastrum racemosum*. J Assoc Physicians India, 2013; 61(5): 339-340.
13. Rodríguez-Gutiérrez G, Carrillo-Casas EM, Arenas R, García-Méndez JO, Toussaint S, Moreno-Morales ME, *et al.*; Mucormycosis in a Non-Hodgkin lymphoma patient caused by *Syncephalastrum racemosum*: case report and review of literature. Mycopathologia, 2015; 180(1-2): 89-93.
14. Strasser MD, Kennedy RJ, Adam RD; Rhinocerebralmucormycosis. Therapy with Amphotericin B lipid Complex. Arch Intern Med, 1996; 156(3): 337-9.