### **Scholars Journal of Applied Medical Sciences (SJAMS)** Sch. J. App. Med. Sci., 2017; 5(10E):4118-4121

©Scholars Academic and Scientific Publisher

(An International Publisher for Academic and Scientific Resources) www.saspublishers.com

ISSN 2320-6691 (Online) ISSN 2347-954X (Print)

DOI:10.36347/sjams.2017.v05i10.061

# A Case of Occult Follicular Carcinoma of Thyroid with Metastasis to the Vertrebra: Role of FNAC in the Diagnosis

Dr. Adity Sharma<sup>1</sup>, Dr. Aparna Dutta<sup>2</sup>, Dr. Cheng Khow Weingken<sup>3</sup>

- <sup>1</sup>Professor, Department of Pathology, Assam Medical College, Dibrugarh, Assam
- <sup>2</sup>Assistant Professor, Department of Pathology, Assam Medical College, Dibrugarh, Assam
- <sup>3</sup>Post- Graduate Trainee, Department of Pathology, Assam Medical College, Dibrugarh, Assam

### Case Report

## \*Corresponding author

Dr. Cheng Khow Weingken

#### **Article History**

Received: 17.10.2017 Accepted: 23.10.2017 Published: 30.10.2017



Abstract: Carcinoma of thyroid is not very common. Bony metastasis of thyroid carcinoma is even rarer. We present a case of follicular carcinoma of thyroid coming with initial presentation of pain in the lower back. Radiological imaging showed a SOL in the vertebra. On Clinical examination, a thyroid swelling was also noted. FNAC of both the SOL in the vertebra and thyroid swelling was done, which revealed feature suggested of follicular neoplasm of thyroid. Subsequent Histopathological examination further confirmed the diagnosis. We conclude that metastatic thyroid carcinoma should be considered in the differential diagnosis of patient coming with lump in the vertebra or patient coming with signs and symptoms of spinal compression.

**Keywords:** Metastasis, Follicular carcinoma of thyroid, Vertebra, FNAC

### INTRODUCTION

Carcinoma of thyroid is not very common. It accounts for approximately 1% of all new malignant disease and about 0.5% of cancers in men and 1.5% in women [1]. Thyroid carcinoma includes 5 histological subtypes: papillary thyroid carcinoma, follicular thyroid carcinoma (FTC), medullary thyroid carcinoma, undifferentiated carcinoma and poorly differentiated carcinoma. Thyroid carcinoma is more prevalent in the middle-aged or old and in females. On the other hand papillary malignancy typically occurs in young females and also sometimes in children, while follicular malignancy most commonly affects middle-aged females. Anaplastic thyroid cancer is most commonly seen in the elderly [2, 3].

In about 90% of cases, thyroid carcinoma present as thyroid nodules. Rarely, it can present as cervical lymphadenopathy, or distant metastasis in the lungs, bone, liver or brain [4-6]. Only 3-15% of patients with thyroid cancer come with distant metastasis at the time of presentation. In about 6-20% of patients, distant metastasis occurs later [7].

Thyroid carcinoma metastasises preferentially to lung followed by bony metastasis. Bony metastasis occurs in approximately 2–13% of cases. They are more prevalent in follicular cancer (7–28%) than in papillary cancer (1.4-7%)[4]. Follicular carcinoma of thyroid, because of its tendency to invade blood vessels, is more likely to metastasize to distant organs rather than to regional lymph nodes. The great majority of bone metastasis occurs in regions where blood flow is high, such as the axial skeleton red marrow in vertebrae, ribs and hips. The spinal lesions are mostly osteolytic. Spinal metastasis typically affect the thoracic (6080%), lumbar (15–30%) and cervical spine (<10%) with the preferred route of metastasis to the spine being via the arterial or venous -Batson's venous plexus - vessels resulting in multifocal lesions [1]. Spinal metastasis are particularly debilitating as they often cause pain, fractures, spinal cord compressions and affect mobility and quality of life. The remission rate in bony metastasis is 7–20% [8].

Patients with differentiated thyroid carcinoma have a 10-year survival rate of 80-95%. However in cases of distant metastases, the overall 10-year survival rate decreases and is about 40%. On the other hand, in cases where bony metastases are present, the 10- year survival rate was reported to range from 13 to 21%[9,4].

The diagnostic modalities in spinal metastasis include FNAC of the both the primary and the metastasis site along with histopathological correlation.

Radiological imaging is also useful tools in the diagnosis. CT and MRI scans are useful in providing high resolution imaging of the spine. Bone scintigraphy and other nuclear studies, such as FDG-PET and SPECT, are also used for localisation of lesions and have high sensitivity and specificity. In this article, we would like to highlight the role of FNAC in the diagnosis of follicular carcinoma of thyroid with metastasis to the vertrebra.

#### CASE REPORT

A 38 year old female came to the OPD with the chief complain of pain in the lower back for the last 3-4 months. She also complained of tingling and numbness in both her lower limbs. MRI was done which revealed lobulated SOL involving posterior elements of L1 vertebra with relative sparing of the left pedicle and transverse process extending into the spinal canal and causing moderate canal stenosis, with features suggestive of metastatic lesion. USG whole abdomen and chest X ray did not reveal any abnormalities. Routine blood examination was unremarkable.

Patient also had swelling of the thyroid gland for the last 15-20 years. The swelling was approx. 2cm

X 1.5 cm, moved with deglutition, non-tender, firm and the overlying skin had burnt scar which was from a previous history of burn. She had no difficulty in swallowing and had no history of change in voice. No significant family history was noted. USG of the thyroid gland showed features suggestive of multinodular goiter.

FNAC was advised. CT guided FNAC of the vertebral swelling revealed features suggestive of metastatic deposits of follicular neoplasm of thyroid. FNAC of the thyroid swelling was also done and it was diagnosed as a case of follicular neoplasm.

Subsequently, tumoural excision was done and the mass was sent for histopathological examination. Histopathological findings were consistent with carcinoma, with features of metastatic follicular carcinoma of thyroid. The patient also underwent total thyroidectomy 45 days later, and the histopathological result was verified as follicular carcinoma of thyroid. The patient made an uneventful recovery and on further follow-up she was doing fine.

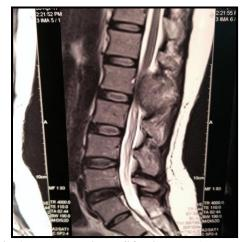

Fig-1: MRI showing a SOL in the L1 vertebra

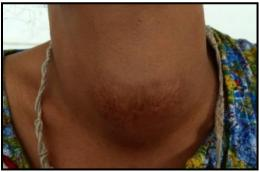

Fig-2: Thyroid swelling in the patient

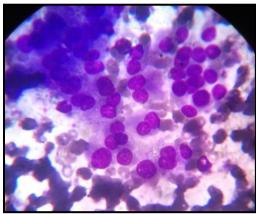

Fig-3: CT guided FNAC of the vertebral mass showing deposits of malignant thyroid follicular cells in a background of colloid and haemorrhange

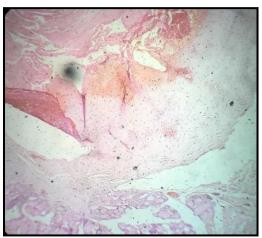

Fig-4: Histological picture of follicular carcinoma of thyroid

### DISCUSSION

In humans, about 1% of cancer is thyroid in origin[10]. Among the thyroid carcinomas, follicular carcinoma is the second most common differentiated thyroid malignancy and accounts for 10% to 20% of differentiated thyroid carcinomas[9]. It is usually seen in elderly females, most commonly in those with a history of long-standing nontoxic multinodular goiter. Follicular carcinomas of thyroid are associated with a favorable prognosis except when they present with distant metastasis[11]. Lung and bone are the two most favored sites of metastases[12]. Bone metastases from follicular carcinoma tend to be multiple and more often to the ribs, vertebra and sternum[13].

Solan reported that about 25% of patients with follicular carcinoma have distant metastasis[14]. Harkness et al reported the incidence of distant metastatic spread from angioinvasive follicular carcinoma as 10% to 50%[15]. The incidence of presentation with distant metastasis increases among patients over 45 year of age, and the age at presentation is a very important prognostic factor in metastatic

thyroid carcinomas. Nam et al reported that 75% of patients with distant metastasis from thyroid carcinomas die within five years of diagnosis[16]. McCormack stated that the reported incidence of distant metastasis of thyroid malignancy to bone ranged from less than 1% to more than 40%[17]. Baron et al reported that in 127 autopsy specimens with spinal neoplasms, only three cases of metastasis of the thyroid carcinoma to the thoracolumbar spine were found[18]. Although there are few reports regarding initial presentation of a patient with distant metastasis leading to the diagnosis of follicular thyroid carcinoma, metastasis of thyroid carcinoma presenting as a distal spinal cord compression is extremely rare. Shaha et al. reported the incidence of distant metastasis as 11% in 1038 patients with thyroid cancer, in which 4% presented initially with distant metastatic carcinoma[19]. Folliküler T et al. reported a case of metastasis of follicular carcinoma of thyroid to the lumbar vertebrae resulting in spinal compression[14].

Multi-disciplinary approach is necessary for the treatment and for to better prognosis even in cases of distant metastasis of thyroid carcinomas. Early diagnosis and initiation of the treatment also play a role in better prognosis. FNAC because of its simplicity, reliability, rapidity and accuracy can prove to be a valuable tool in early diagnosis. As seen in our case, it can provide a clue in diagnosis of metastasis of occult thyroid carcinomas.

### **CONCLUSION**

In conclusion, metastatic thyroid carcinoma should be considered in the differential diagnosis of patient coming with spinal metastasis and resulting in spinal cord compression. Also FNAC can provide valuable preoperative diagnostic informations in such cases and provide early diagnosis and better prognosis.

### REFERENCES

- Ramadan S, Ugas MA, Berwick RJ, Notay M, Cho H, Jerjes W, Giannoudis PV. Spinal metastasis in thyroid cancer. Head & neck oncology. 2012 Jun 25;4(1):39.
- 2. Sherman SI. Thyroid carcinoma. Lancet. 2003 Feb; 361(9356): p. 501-511.
- 3. Kilfoy BA, Zheng T, Holford TR, Han X, Ward MH, Sjodin A, Zhang Y, Bai Y, Zhu C, Guo GL, Rothman N. International patterns and trends in thyroid cancer incidence, 1973–2002. Cancer Causes & Control. 2009 Jul 1;20(5):525-31.
- 4. Muresan MM, Olivier P, Leclere J, Sirveraux F, Brunaud L, Klein M. Bone metastases from differentiated thyroid. Endocrine-Related Cancer. 2008;(15): p. 37-49.
- Demura S, Kawahara N, Murakami H, Abdel-Wanis ME, Kato S, Yoshioka K, Tomita K, Tsuchiya H. Total en bloc spondylectomy for spinal metastases in thyroid carcinoma. Journal of Neurosurgery: Spine. 2011 Feb;14(2):172-6.
- Hindié E, Zanotti-Fregonara P, Keller I, Duron F, Devaux JY, Calzada-Nocaudie M, Sarfati E, Moretti JL, Bouchard P, Toubert ME. Bone metastases of differentiated thyroid cancer: impact of early 131I-based detection on outcome. Endocrine-related cancer. 2007 Sep 1;14(3):799-807.
- 7. Nixon IJ, Whitcher MM, Palmer FL, Tuttle RM, Shaha AR, Shah JP, Patel SG, Ganly I. The impact of distant metastases at presentation on prognosis in patients with differentiated carcinoma of the thyroid gland. Thyroid. 2012 Sep 1;22(9):884-9.
- 8. Eustatia-Rutten CF, Romijn JA, Guijt MJ, Vielvoye GJ, Van den Berg R, Corssmit EP, Pereira AM, Smit JW. Outcome of palliative embolization of bone metastases in differentiated thyroid carcinoma. The Journal of Clinical Endocrinology & Metabolism. 2003 Jul 1;88(7):3184-9.
- 9. Kuşaslan R, Vartanoğlu T, Hepgül G, Altınel Y, Yigitbas H, Öncü M. Metastasis of Follicular

- Thyroid Carcinoma to the Vertebra: A Case Report. Ann Clin Case Rep. 2016; 1.;1114.
- ul Haq RN, Khan BA, Chaudhry IA. Prevalence of malignancy in goitre—a review of 718 thyroidectomies. J Ayub Med Coll Abbottabad. 2009 Dec 1;21(4):134-6.
- 11. Cobin RH, Gharib H, Bergman DA, Clark OH, Cooper DS, Daniels GH, Dickey RA, Duick DS, Garber JR, Hay ID, Kukora JS. AACE/AAES medical/surgical guidelines for clinical practice: management of thyroid carcinoma. American Association of Clinical Endocrinologists. American College of Endocrinology. Endocrine practice: official journal of the American College of Endocrinology and the American Association of Clinical Endocrinologists. 2001;7(3):202.
- 12. Martin s, maurice t, vathaire fd, catherine h, gardet p, travagli jp, fragu p, lumbroso j, caillou b, parmentier c. Long-term results of treatment of 283 patients with lung and bone metastases from differentiated thyroid carcinoma. The journal of clinical endocrinology & metabolism. 1986 oct 1;63(4):960-7.
- 13. Zettinig G, Fueger BJ, Passler C, Kaserer K, Pirich C, Dudczak R, Niederle B. Long-term follow-up of patients with bone metastases from differentiated thyroid carcinoma–surgery or conventional therapy?. Clinical endocrinology. 2002 Mar 1;56(3):377-82.
- Folliküler T, Lomber K, Metastaz V, Sunumu O. Metastasis of Follicular Carcinoma of the Thyroid to the Lumbar Vertebrae: A Case Report. Turkish Neurosurgery. 2005; 15(1): p. 32-35.
- Harness JK, Thompson NW, Sisson JC, Beierwaltes WH. Differentiated thyroid carcinomas. Treatment of distant metastases. Arch Surg. 1974 April; 108(4).
- 16. Nam M, Chu YC, Choe W, Kim SJ, Hang SB, Kim YJ, et al. Metastatic follicular thyroid carcinoma to the thymus in a 35-year-old woman. Yonsei medical journal. 2002; 43: p. 665-669.
- 17. McCormack KR. Bone metastasis from thyroid carcinoma. Cancer. 1966; 19: p. 181-184.
- 18. Baron K, Hirano A, Araki S, Terry RD. Experience with metastatic neoplasms involving the spinal cord. Neurology. 1959; 9: p. 91-106.
- 19. Shaha, AR, Shah JP, Loree TR. Differentiated thyroid cancer presenting initially with distant metastasis. American journal of surgery. 1997; 174: p. 474-476.