Scholars Journal of Medical Case Reports

Abbreviated Key Title: Sch J Med Case Rep ISSN 2347-9507 (Print) | ISSN 2347-6559 (Online) Journal homepage: https://saspublishers.com

Small Bowel Volvulus on Incomplete Common Mesentery - A Rare Complication in Adults: A Case Report

Y. Bouktib^{1*}, B. Boutakioute¹, M Ouali Idrissi¹, N Cherif Idrissi Ganouni¹, Cheikh Malaaynine M.F², Rabbani K², Louzi A², Finech.B²

DOI: <u>10.36347/sjmcr.2021.v09i10.021</u> | **Received:** 22.08.2021 | **Accepted:** 27.09.2021 | **Published:** 21.10.2021

*Corresponding author: Y. Bouktib

Abstract Case Report

A small bowel volvulus on the common mesentery was discovered in an 18-year-old young adult of occlusive syndrome associated with septic shock. In this observation it is the imaging which made the diagnosis by showing the volvulus and by visualizing the anomaly of intestinal rotation. We are doing a literature review of this rare entity. **Keywords:** Small bowel volvulus, common mesentery, ultrasound, CT scan.

Copyright © 2021 The Author(s): This is an open-access article distributed under the terms of the Creative Commons Attribution 4.0 International License (CC BY-NC 4.0) which permits unrestricted use, distribution, and reproduction in any medium for non-commercial use provided the original author and source are credited.

Introduction

Common mesentery is a birth defect in the rotation of the digestive tract. It is characterized by the persistence of an embryonic anatomical arrangement secondary to an abnormality of rotation of the primary umbilical loop, thus constituting a meso common to the entire intestinal loop and an extremely short root of the mesentery [1]. It is a rare entity in adults. The fact that this pathology is exceptional in adulthood and that its symptomatology is quite varied is a source of many errors, diagnostic and therapeutic delay to the point that the majority of cases are diagnosed post-mortem. The causes of its late revelation are still unknown [2]. The most dreaded complication is total hail volvulus.

We report the case of a small bowel volvulus on an incomplete common mesentery in an 18-year-old patient with no pathological history admitted in our training in occlusive syndrome.

OBSERVATION

This is an 18-year-old patient admitted for occlusive syndrome which has been evolving for two weeks, complicated by septic shock with altered state of consciousness. On clinical examination, there was hyperthermia (38.6 ° C), hypotension (84/58 mmHg), polypnea 31 cpm; tachycardia at 108 bpm, mucocutaneous pallor, cold extremities with mottling. Glasgow's score was 11/15. In addition, the abdomen was slightly distended with diffuse sensitivity. The

rectal bulb was empty on digital rectal examination. The biological assessment showed hyperleukocytosis (22.2 G/L) predominantly neutrophilic (18.4 G / L), a strongly positive CRP (110 mg / L), hyponatremia (107 mmol / L). It was associated with functional renal failure with low glomerular filtration rate. She has benefited from a medical vascular filling with probabilistic antibiotic therapy. The abdominal ultrasound carried out concluded in an epigastric intestino-mesenteric mass showing the sign of the vortex associated with a significant fluid dilation of the digestive loops (Figure 1, Figure 2). A positional abnormality of the mesenteric vessels was found on color Doppler with the superior mesenteric artery which is located to the right of the vein. Neither the transit of the hail nor the barium enema was performed. Abdominal CT also found a rounded mass centered on the superior mesenteric axis suggesting a common mesentery-type anomaly complicated by volvulus (Figure 3, Figure 4). The patient underwent surgical exploration which confirmed the diagnosis of small bowel volvulus over incomplete mesentery (Figure 5). Furthermore, laparotomy revealed extensive and irreversible necrosis of the small loops with medium abundance suffering fluid. The gesture consisted of an anti-clockwise detorsion of the volvulus with resection of almost all of the small intestine from the first jejunal loop up to 60 cm from the ilio-coecal junction (Figure 6). The postoperative follow-up was unfavorable marked by the death of the patient on D3 postoperative.

¹Radiology Department, ER-RAZI Hospital, Mohammed VI University Hospital, Marrakech, Morocco

²Department of Visceral Surgery, ER-RAZI Hospital, Mohammed VI University Hospital, Marrakech, Morocco

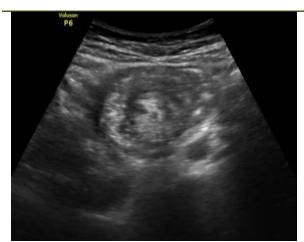

Fig-1: Ultrasound image showing the "whirlpool sign" image

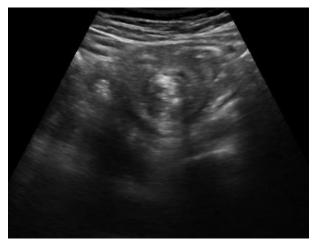

Fig-2: Ultrasound image showing the "whirlpool sign" image

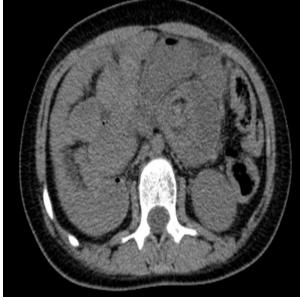

Fig-3: CT without injection of Contrast product showing the "whirlpool sign" image

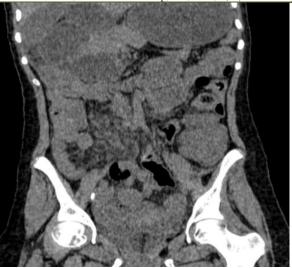

Fig-4: CT without injection of Contrast product showing the "vortex" image

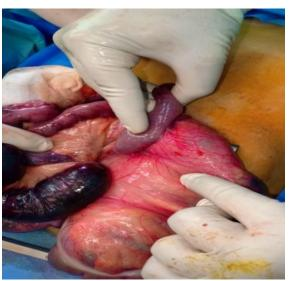

Fig-5: Per-op image showing the common mesentery and total ischemia of the small intestine

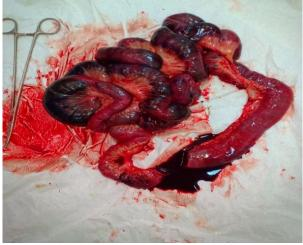

Fig-6: Operative resection piece

Y. Bouktib et al., Sch J Med Case Rep, Oct, 2021; 9(10): 1004-1007

DISCUSSION

Intestinal malrotation corresponds to a defect in rotation and mating of the primary intestinal loop during embryonic life.

First described in 1915 by Frazer and Robbins [4], bowel rotation occurs gradually in three stages in a counterclockwise direction. The 1st stage takes place in a sagittal plane, following a 90 ° anti-clockwise rotation around the mesenteric axis. The 2nd stage of the rotation consists of a complete reintegration of the midgut into the abdominal cavity associated with a new 90° anti-clockwise rotation. The 3rd stage consists of an additional 90° anti-clockwise rotation, followed by joining of the duodenum, ascending colon and descending colon, thus giving the so-called "normal" anatomical position of the intestine, at 270 °.

When the rotation stops in the 2nd stage, we speak of "incomplete common mesentery" at 180°. This anomaly is exceptional in adults. The prevalence of these birth defects in adulthood is estimated to be in the range of 0.2% to 0.5%; age at which they very often remain asymptomatic and therefore undiagnosed [5].

In these asymptomatic patients, the diagnosis may be revealed during attacks of ectopic appendicitis [6] or incidentally during radiological examination.

On the other hand, the diagnosis of total small bowel volvulus can be made in very varied circumstances, in this case in complicated forms. complications of bowel rotation Indeed, the abnormalities can be acute or chronic in adults. The acute progressive complications include duodenal occlusions by bridle as well as the total volvulus of the small intestine which remains exceptional in adults and whose prognosis is appalling. Chronic complications result from incomplete duodenal stenosis or chronic small bowel volvulus with mesenteric arterial insufficiency.

Thus, small bowel volvulus can be found in circumstances such as: in the emergency room with a picture of acute intestinal obstruction, or even a state of shock that can lead to death, or even before a picture of repeated abdominal pain more or less associated with transit disorders. This is the case of the patient whose observation we report here in whom the diagnosis was revealed by an occlusive syndrome associated with septic shock [7].

Likewise, it has been reported that, rarely, the diagnosis could arise accidentally after another surgery as has been described in cholecystectomy surgery [8,9] or appendectomy [10,11].

Computed tomography (CT) with injection of contrast product is the gold standard for the diagnosis of

total small bowel volvulus on incomplete common mesentery in adults [12].

However, Doppler ultrasound can also approach the diagnosis [13] in this case in children. Non-invasive, it makes it possible to highlight the anomaly of rotation by visualizing the superior mesenteric artery to the right of the superior mesenteric vein [13], and above all, to show the volvulus of the small intestine with its turns of torsion around the mesenteric axis, Superior.

As for the tomodensitometry with injection of contrast product, the sign of the "vortex" seems to be pathognomonic for the majority of authors. It corresponds to the tendril of the mesentery visible in the middle position, in front of the aorta and at the level of the superior mesenteric artery, around which come "wrap" the superior mesenteric vein and the proximal jejunum. Images with injections show verticalization, or inversion, of the superior mesenteric vessels, with a vein placed above or to the left of the artery [14], although this sign is not constant.

In our case, we did not inject a contrast product, because on the one hand the patient was in renal failure and on the other hand because the ultrasound-CT pair (without injection) was quite suggestive. . We do not however refute the importance of the injection of the PDC.

Failure to recognize this diagnosis may result in extensive necrosis of the small bowel which can be fatal or lead to short bowel syndrome [3]. Our case is the typical example with irreversible necrosis of the hailstones discovered during laparotomy.

The treatment of acute small bowel volvulus due to intestinal malrotation is a surgical emergency. Ladd's procedure remains the benchmark [15], both in adults and children. It consists of a median laparotomy followed by reduction of the volvulus by untwisting (in an anti-clockwise direction most often), a section of the flanges responsible for the shortening of the mesenteric root, a fixation of the intestine in complete common mesentery to avoid any recurrence and finally an appendectomy of principle. The evolution is then generally favorable, provided that the diagnosis and the therapeutic management were carried out quickly. In the case reported here.

CONCLUSION

The volvulus of the colon on common mesentery is a rare entity in adults and whose diagnosis made by radiological examination; which examination must not show any delay. It is therefore imperative to evoke this diagnosis early, in order to decide immediately on the surgical procedure and to limit the heavy mortality linked to its ignorance. The prognosis of total small bowel volvulus is that of the occlusive syndrome, of the microbial overgrowth it causes and strongly depends on the time taken to take charge and the terrain.

Conflicts of interest

The authors declare no conflict of interest.

Contributions from the authors

All authors have read and approved the final version of this manuscript.

REFERENCES

- 1. Plouard, C., Rivoal, E., Broussine, L. (2008). Small bowel volvulus on common mesentery: Interest of doppler ultrasound: about a case. *J Radiol*, *81*(2); 151-153. PubMed | Google Scholar.
- 2. Peycelon, M., Kotobi, H. (2012). Complications of embryological abnormalities in intestinal rotation: management in adults. EMC Surgical techniques Digestive system, 7(4): 1-12. PubMed | Google Scholar.
- 3. Kotobi, H., Tan, V., Lefèvre, J., Duramé, F., Audry, G., & Parc, Y. (2017). Total midgut volvulus in adults with intestinal malrotation. Report of eleven patients. *Journal of visceral surgery*, 154(3), 175-183.
- 4. Frazer, J. E., & Robbins, R. H. (1915). On the factors concerned in causing rotation of the intestine in man. *Journal of anatomy and physiology*, 50(Pt 1), 75.
- 5. Gamblin, T. C., Stephens Jr, R. E., Johnson, R. K., & Rothwell, M. (2003). Adult malrotation: a case report and review of the literature. *Current surgery*, 60(5), 517-520.
- 6. Sarazin, R., Voisin, R., Sarroste, J. (1967). Common mesenterium discovered in adults during acute appendicitis. *Journal of Medicine of Bordeaux*, 144; 1556-61. PubMed | Google Scholar.

- 7. Amaral, L., Quintanilha, R., Bernardo, L. (2009). Intestinal malrotation in the elderly. Am Surg, 2009; 75(7); 631-3. PubMed | Google Scholar.
- 8. Ferguson, L., Higgs, Z., Brown, S., McCarter, D., & McKay, C. (2008). Intestinal volvulus following laparoscopic surgery: a literature review and case report. *Journal of Laparoendoscopic & Advanced Surgical Techniques*, 18(3), 405-410.
- 9. Lin, P. H., Koffron, A. J., Heilizer, T. J., & Lujan, H. J. (1999). Intestinal volvulus following laparoscopic cholecystectomy. Surgical Laparoscopy Endoscopy & Percutaneous Techniques, 9(2), 140-142.
- 10. Ly, J. Q. (2002). Malrotation rapidly progressing to midgut volvulus following recent laparoscopic surgery. *Journal of Emergency Medicine*, 23(3), 295-296.
- 11. Cuadra, S. A., Khalife, M. E., Char, D. J., Wax, M. R., & Halpern, D. (2002). Intestinal obstruction from midgut volvulus after laparoscopic appendectomy. Surgical Endoscopy and Other Interventional Techniques, 16(1), 215-215.
- 12. Fukuya, T., Brown, B. P., & Lu, C. C. (1993). Midgut volvulus as a complication of intestinal malrotation in adults. *Digestive diseases and sciences*, 38(3), 438-444.
- Plouard, C., Rivoal, E., Broussine, L., Blondin, G., & Trellu, X. (2000). Small bowel volvulus due to midgut malrotation: value of Doppler sonography. A case report. *Journal de radiologie*, 81(2), 151-153.
- 14. Geoghegan, J. G., Maher, M., McNally, O. M., & Kirwan, W. O. (1994). Acute midgut volvulus following laparoscopic cholecystectomy. *Surgical endoscopy*, 8(8), 903-903.
- 15. Peycelon, M., Kotobi, H. (2012). Complications of embryological abnormalities in intestinal rotation: management in adults. EMC Surgical techniques Digestive system, *7*(4); 1-12.